## Correction: A 74-year-old woman with dyspnoea and a mass in the right atrium

Rijlaarsdam MA, van Boven WJ, Planken RN, *et al.* A 74-year-old woman with dyspnoea and a mass in the right atrium. *BMJ Case Reports* 2018; doi:10.1136/bcr-2017-222261.

In the published paper, the correct figure 4 should have been:



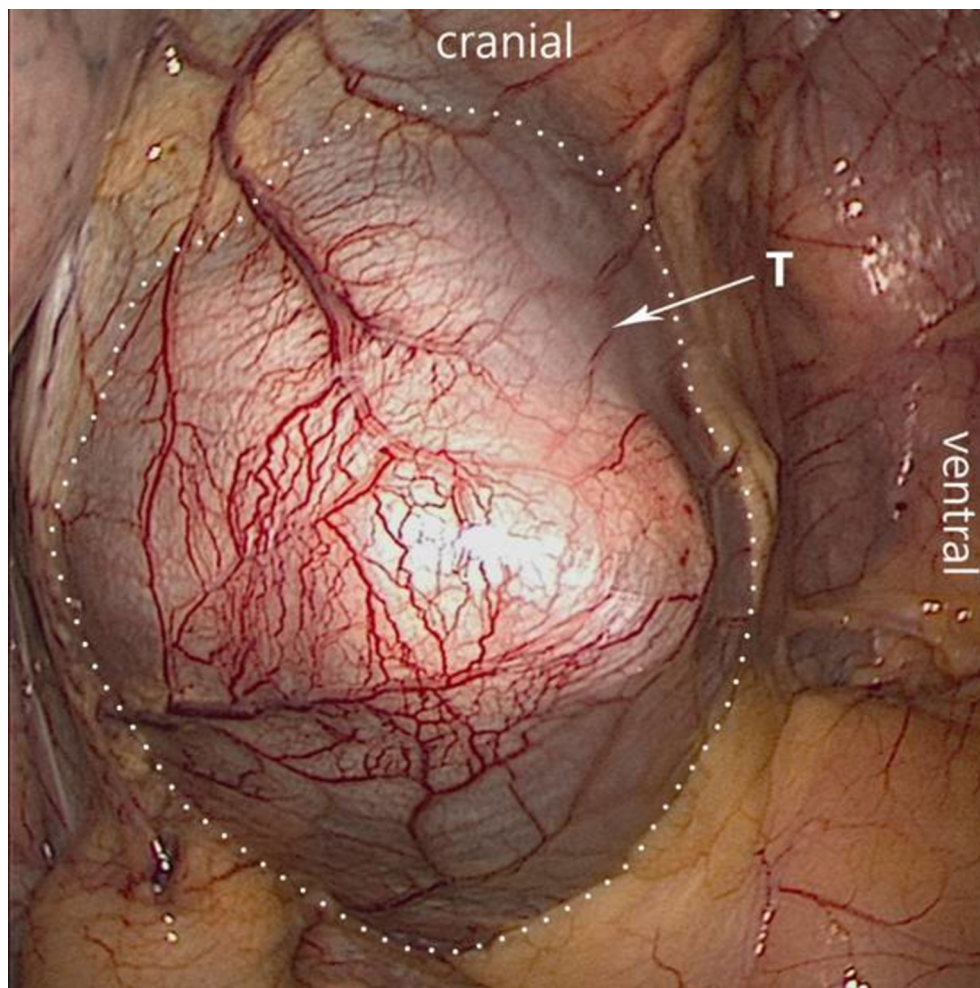

Furthermore, the acknowledgement section was missing; it should have been as follows:

The authors would like to thank our colleagues in the Academic Medical Centre, Amsterdam (NL) for their support in describing the clinical course and the various diagnostic modalities/images: W.E.M. Kok MD PhD (department of cardiology), S.M. Boekholdt MD PhD (department of cardiology), R. Britstra MD PhD (department of Pathology) and A.H.G. Driessen MD PhD (department of cardio-thoracic surgery). We thank our colleagues from the Rode Kruis Hospital, Beverwijk (NL) for providing details about the initial presentation and management of this patient (M.A.C. Koole MD & R. Kist MPA).

© BMJ Publishing Group Ltd (unless otherwise stated in the text of the article) 2018. All rights reserved. No commercial use is permitted unless otherwise expressly granted.

*BMJ Case Rep* 2018. doi:10.1136/bcr-2017-222261corr1



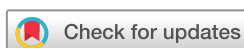

Copyright 2018 BMJ Publishing Group. All rights reserved. For permission to reuse any of this content visit <http://group.bmj.com/group/rights-licensing/permissions>.  
BMJ Case Report Fellows may re-use this article for personal use and teaching without any further permission.

Become a Fellow of BMJ Case Reports today and you can:

- ▶ Submit as many cases as you like
- ▶ Enjoy fast sympathetic peer review and rapid publication of accepted articles
- ▶ Access all the published articles
- ▶ Re-use any of the published material for personal use and teaching without further permission

For information on Institutional Fellowships contact [consortiasales@bmjgroup.com](mailto:consortiasales@bmjgroup.com)

Visit [casereports.bmj.com](http://casereports.bmj.com) for more articles like this and to become a Fellow