

Images in...

Dyspnoea-fasciculation syndrome: 'the clue is in the title'

James Rigby,¹ Andrew Holton,² Jonathan Partridge,³ Duwarakan Satchithananda¹¹Department of Cardiology, University Hospital of North Staffordshire, Stoke-on-Trent, UK²Department of Neurophysiology, University Hospital of North Staffordshire, Stoke-on-Trent, UK³Department of Neurology, University Hospital of North Staffordshire, Stoke-on-Trent, UK

Correspondence to Dr James Rigby, jamesrigby1@hotmail.co.uk

DESCRIPTION

A non-smoking 71-year-old man had suffered myocardial infarction 6 years back. After a circumflex angioplasty, he remained asymptomatic with moderately impaired left ventricular function. This was unchanged when he presented with 6 months' progressive breathlessness and orthopnoea, but no chest pain. There was insufficient evidence on CT to explain his restrictive spirometry. A diagnostic coronary angiography was arranged, but soon abandoned when he developed pulmonary oedema while



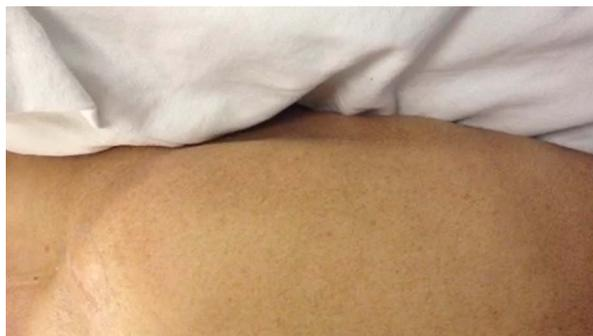

Video 1 Fasciculations in the latissimus dorsi muscle when the patient was lying supine during cardiac catheterisation.

recumbent. Frequent fasciculations were noted (video 1). The pulmonary oedema resolved with treatment, but his type II respiratory failure and orthopnoea persisted. Troponin was not raised.

Retaking the history revealed 3 months' weight loss alongside general weakness. He had noticed he was not able to lift his arms. Over the last 4 months there had been progressive loss of speech articulation, cramps in hands and difficulty in arising from a chair. Ankle jerks were absent.

Clinical neurophysiology revealed sensory responses generally absent or reduced, as were the lower limb motor responses. Motor response in his right hand was not augmented after a 10 s maximal contraction (against Lambert-Eaton myasthenia). There was no decrement in repetitive nerve stimulation. A concentric needle electromyography (EMG) (table 1) identified an active denervation in upper and lower limbs, extending into the cranially innervated territory. Notwithstanding the axonal-type polyneuropathy, disproportionate diffuse motor axonal loss supported amyotrophic lateral sclerosis.

Symptoms improved with non-invasive ventilation, suggesting pulmonary oedema had arisen from insufficient respiratory excursion while recumbent. Dyspnoea-fasciculation syndrome is a presentation of Amyotrophic Lateral Sclerosis.¹ Type II respiratory failure from weakness can underlie orthopnoea, in our case exacerbated when supine for cardiac catheterisation.

Table 1 Findings of concentric needle electromyography that supports the diagnosis of motor neuron disease

Muscle	Spontaneous activity	Motor units	Maximum effort	
			Number	Maximum size (mV)
Right tibialis anterior	Fasciculations 3+ Positive sharp waves 3+ fibrillations 2+	Long-duration polyphasic units	Discrete	4
Left tibialis anterior	Fasciculations 3+ Positive sharp waves 1+ Fibrillations 2+	Long-duration polyphasic units	Discrete	4
Right vastus lateralis	Fasciculations 3+ Fibrillations 2+	Long-duration polyphasic units	Reduced	2.5
Right first dorsal interosseous	Fasciculations 4+	Long-duration polyphasic units	Discrete	4
Right biceps brachii	Fasciculations 3+	Long-duration polyphasic units	Reduced	4
Right trapezius	Fasciculations 2+	Long-duration polyphasic units	Discrete	1

Learning points

- ▶ Though breathlessness is a single reported symptom it can be caused by many individual processes.
- ▶ Orthopnoea should not be assumed to be due to a heart failure without a detailed clinical evaluation. Orthopnoea associated with worsening type II respiratory failure might be neuromuscular or mechanical until proven otherwise.
- ▶ Multiple (and often invasive) investigations are an unacceptable substitute for clinical re-evaluation—including a comprehensive history and examination—irrespective of the perceived time constraints of increasingly busy medical clinics.

Competing interests None.

Patient consent Obtained.

REFERENCE

1. **Scelsa SN**, Yakubov B, Salzman SH. Dyspnea-fasciculation syndrome; early respiratory failure in ALS with minimal motor signs. *Amyotroph Lateral Scler Other Motor Neuron Disord* 2002;**3**:239–43.

Copyright 2012 BMJ Publishing Group. All rights reserved. For permission to reuse any of this content visit <http://group.bmj.com/group/rights-licensing/permissions>.
BMJ Case Report Fellows may re-use this article for personal use and teaching without any further permission.

Please cite this article as follows (you will need to access the article online to obtain the date of publication).

Rigby J, Holton A, Partridge J, Satchithananda D. Dyspnoea-fasciculation syndrome: 'the clue is in the title'. *BMJ Case Reports* 2012;10.1136/bcr-2012-007357, Published XXX

Become a Fellow of BMJ Case Reports today and you can:

- ▶ Submit as many cases as you like
- ▶ Enjoy fast sympathetic peer review and rapid publication of accepted articles
- ▶ Access all the published articles
- ▶ Re-use any of the published material for personal use and teaching without further permission

For information on Institutional Fellowships contact consortiasales@bmjgroup.com

Visit casereports.bmj.com for more articles like this and to become a Fellow