

# Bilateral acute posterior multifocal placoid pigment epitheliopathy (APMPPE) following SARS-CoV-2 mRNA vaccine

Kealan McElhinney  , Robert McGrath, Edward Ahern, Eamonn O'Connell

Ophthalmology, Cork University Hospital, Cork, Ireland

**Correspondence to**  
Dr Kealan McElhinney;  
mcelhik@tcd.ie

Accepted 16 June 2022

## DESCRIPTION

A woman in her 40s presented to the eye emergency department with lethargy, headache and blurred vision 2 weeks after receiving her second dose of SARS-CoV-2 mRNA (Comirnaty, Pfizer-BioNTech Manufacturing). Her best-corrected visual acuity (BCVA) was 6/18 and 1/60 in her right and left eyes, respectively. She had no relevant medical history and was a non-smoker.

Clinical examination showed bilateral anterior uveitis, vitritis and multiple yellow-white placoid lesions at the level of the retinal pigment epithelium (RPE) at the posterior pole in both eyes (figure 1A,B). Fundus fluorescein angiography (FFA) showed correlating well-circumscribed lesions with early dense hypofluorescence, followed by late hyperfluorescence (figure 1C,D). Optical coherence tomography (OCT) showed hyperreflectivity and disruption to the outer retinal layers from outer plexiform layer (OPL) to the RPE in both foveae (figure 2A,B). Serological investigations and a chest X-ray ruled out infectious, autoimmune and inflammatory aetiologies while MRI of the brain ruled out central nervous system (CNS) vasculitis. Ocular differential diagnoses included infectious uveitis (syphilis, tuberculosis, viral, fungal, toxoplasma), choroidal metastases and 'white-dot syndromes'



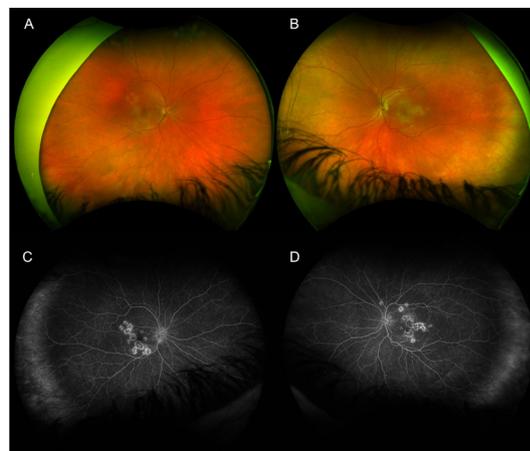

**Figure 1** (A, B) Widefield fundus photograph (Optos 'California', Optos, Scotland) of the right and left eye, respectively, showing multiple creamy yellow-white placoid lesions at the posterior pole. (C, D) widefield late phase fluorescein angiogram of the right and left eye, respectively, showing dense hypofluorescent placoid lesions surrounded by late irregular hyperfluorescent leakage.



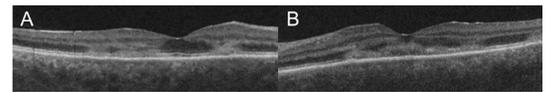

**Figure 2** (A, B) Macular optical coherence tomography (Cirrus 5000, Carl Zeiss Meditec, Dublin, USA) of the right and left eye, respectively, showing hyperreflectivity from to the outer retinal layers from outer plexiform layer to the RPE with associated disruption and loss of the ellipsoid zone in both foveae. RPE, retinal pigment epithelium.

such as serpiginous chorioretinitis, multiple evanescent white dot syndrome, birdshot chorioretinopathy, Vogt-Koyanagi-Harada syndrome and multifocal choroiditis. Neurological differentials included lymphoma, autoimmune-related vasculitis, sarcoidosis and meningitis.

Given the correlation of symptoms and signs, and the absence of another diagnosis, a diagnosis of acute posterior multifocal placoid pigment epitheliopathy (APMPPE) was made and the patient was started on intravenous methylprednisolone therapy for 3 days, followed by oral prednisolone. After steroid therapy, the patient noted a slow return of BCVA to 6/9 OU with improvement in systemic symptoms.

APMPPE is a bilateral idiopathic inflammatory chorioretinopathy classified as a white dot syndrome.<sup>1</sup> APMPPE has an estimated incidence of 0.15 cases per 100 000 persons with a peak onset between the second to fourth decades and no gender predilection.<sup>2,3</sup> Risk factors for APMPPE include autoimmune diseases,<sup>3</sup> infection<sup>4</sup> and human leucocyte antigens B7/DR2 haplotypes.<sup>5</sup> Interestingly, some reports have described the onset of APMPPE after vaccinations for polio, tetanus, varicella, hepatitis A/B, meningococcal C, yellow fever, typhoid, influenza and COVID-19.<sup>4,6,7</sup>

Patients with APMPPE can report asymmetric, subacute visual impairment with central/paracentral scotoma, photopsia and/or metamorphopsia.<sup>8</sup> One-third of APMPPE cases experience a viral prodrome prior to APMPPE symptom onset.<sup>1,9</sup> Neurological symptoms such as headache and sensorineural hearing loss may require imaging to rule out CNS vasculitis.<sup>10</sup>

Hallmark clinical features include bilateral, multiple, large (1–2 disc diameters), creamy yellow-white placoid lesions at the level of RPE and choroid throughout the posterior pole.<sup>8</sup> Associated findings may include mild anterior uveitis/vitritis/



© BMJ Publishing Group Limited 2022. No commercial re-use. See rights and permissions. Published by BMJ.

**To cite:** McElhinney K, McGrath R, Ahern E, et al. *BMJ Case Rep* 2022;**15**:e250346. doi:10.1136/bcr-2022-250346

## Images in...

## Patient's perspective

At the time, I was completely exhausted all the time and did not feel myself. When my vision became blurred I knew I had to see my general practitioner. Thankfully, after a number of weeks, I am feeling much better with much more energy.

## Learning points

- ▶ Acute posterior multifocal placoid pigment epitheliopathy (APMPPE) may develop as an immune response to vaccine administration and should be considered in young to middle-aged patients with bilateral vision impairment following SARS-CoV-2 mRNA vaccination.
- ▶ Steroid treatment may be considered in APMPPE with foveal involvement to prevent visual acuity loss.
- ▶ Patients with a new diagnosis of APMPPE and neurological symptoms may require a full neurological and systemic work up rule out potentially fatal central nervous system vasculitis.

papillitis with cystoid macular oedema rare. FFA demonstrates early hypofluorescent lesions followed by late, irregular hyperfluorescence.<sup>8 11</sup> OCT shows hyperreflective lesions from the OPL to the RPE with ellipsoid zone loss.<sup>12 13</sup> When quiescent, focal photoreceptor/RPE atrophy may occur at site of resolved placoid lesions.<sup>9 12-14</sup>

APMPPE is usually self-limiting with resolution of visual symptoms typically occurring by 4–8 weeks. However, 25% of individuals may have foveal involvement and a visual prognosis limited to BCVA of  $\geq 6/15$ .<sup>15</sup> There is currently no consensus on treatment, however, steroids have been reported to be beneficial in cases with macular involvement or associated CNS vasculitis.<sup>12</sup> APMPPE recurrence/persistent is rare and may represent relentless placoid chorioretinitis if lasting  $\geq 6$  months.<sup>2 16 17</sup>

**Contributors** KM: responsible for manuscript creation. RM: responsible for learning points and overall editing of manuscript. EA: responsible for creation of figures and legends. EO'C: treating Ophthalmologist, provided oversight and guidance of project as well as consultant editing of manuscript.

**Funding** The authors have not declared a specific grant for this research from any funding agency in the public, commercial or not-for-profit sectors.

**Competing interests** None declared.

**Patient consent for publication** Consent obtained directly from the patient.

**Provenance and peer review** Not commissioned; externally peer reviewed.

Case reports provide a valuable learning resource for the scientific community and can indicate areas of interest for future research. They should not be used in isolation to guide treatment choices or public health policy.

## ORCID iD

Kealan McElhinney <http://orcid.org/0000-0003-3626-8677>

## REFERENCES

- 1 Gass JD. Acute posterior multifocal placoid pigment epitheliopathy. *Arch Ophthalmol* 1968;80:177–85.
- 2 Raven ML, Ringeisen AL, Yonekawa Y, et al. Multi-modal imaging and anatomic classification of the white dot syndromes. *Int J Retina Vitreous* 2017;3:1–19.
- 3 Abu-Yaghi NE, Hartono SP, Hodge DO, et al. White dot syndromes: a 20-year study of incidence, clinical features, and outcomes. *Ocul Immunol Inflamm* 2011;19:426–30.
- 4 Deutman AF, Oosterhuis JA, Boen-Tan TN, et al. Acute posterior multifocal placoid pigment epitheliopathy. Pigment epitheliopathy of choriocapillaris? *Br J Ophthalmol* 1972;56:863–74.
- 5 Van Buskirk EM, Lessell S, Friedman E. Pigmentary epitheliopathy and erythema nodosum. *Arch Ophthalmol* 1971;85:369–72.
- 6 Çomu S, Verstraeten T, Rinkoff JS, et al. Neurological manifestations of acute posterior multifocal placoid pigment epitheliopathy. *Stroke* 1996;27:996–1001.
- 7 Atas F, Kaya M, Saatci AO. Acute multifocal placoid pigment Epitheliopathy-like presentation following the first dose of BNT162B2 COVID-19 vaccination. *Ocul Immunol Inflamm* 2021:1–4.
- 8 Dhaliwal RS, Maguire AM, Flower RW, et al. Acute posterior multifocal placoid pigment epitheliopathy. An indocyanine green angiographic study. *Retina* 1993;13:317–25.
- 9 Holt WS, Regan CD, Trempe C. Acute posterior multifocal placoid pigment epitheliopathy. *Am J Ophthalmol* 1976;81:403–12.
- 10 Kraemer LS, Montgomery JR, Baker KM, et al. Acute posterior multifocal placoid pigment epitheliopathy after immunization with multiple vaccines. *Retin Cases Brief Rep* 2022;16:16–19.
- 11 Heiferman MJ, Rahmani S, Jampol LM, et al. Acute posterior multifocal placoid pigment epitheliopathy on optical coherence tomography angiography. *Retina* 2017;37:2084–94.
- 12 Oliveira MA, Simão J, Martins A, et al. Management of acute posterior multifocal placoid pigment epitheliopathy (APMPPE): insights from multimodal imaging with OCTA. *Case Rep Ophthalmol Med* 2020;2020:1–6.
- 13 Maamari RN, Stunkel L, Kung NH, et al. Acute posterior multifocal placoid pigment epitheliopathy complicated by fatal cerebral vasculitis. *J Neuroophthalmol* 2019;39:260–7.
- 14 Tsuboyama M, Chandler JV, Scharf E, et al. Neurologic complications of acute posterior multifocal placoid pigment epitheliopathy: a case series of 4 patients. *Neurohospitalist* 2018;8:146–51.
- 15 Fiore T, Iaccheri B, Androudi S, et al. Acute posterior multifocal placoid pigment epitheliopathy: outcome and visual prognosis. *Retina* 2009;29:994–1001.
- 16 Asano S, Tanaka R, Kawashima H, et al. Relentless placoid chorioretinitis: a case series of successful tapering of systemic immunosuppressants achieved with adalimumab. *Case Rep Ophthalmol* 2019;10:145–52.
- 17 Desai R, Nesper P, Goldstein DA, et al. Oct angiography imaging in serpinginous choroidopathy. *Ophthalmol Retina* 2018;2:351–9.

Copyright 2022 BMJ Publishing Group. All rights reserved. For permission to reuse any of this content visit <https://www.bmj.com/company/products-services/rights-and-licensing/permissions/>  
BMJ Case Report Fellows may re-use this article for personal use and teaching without any further permission.

Become a Fellow of BMJ Case Reports today and you can:

- ▶ Submit as many cases as you like
- ▶ Enjoy fast sympathetic peer review and rapid publication of accepted articles
- ▶ Access all the published articles
- ▶ Re-use any of the published material for personal use and teaching without further permission

## Customer Service

If you have any further queries about your subscription, please contact our customer services team on +44 (0) 207111 1105 or via email at [support@bmj.com](mailto:support@bmj.com).

Visit [casereports.bmj.com](http://casereports.bmj.com) for more articles like this and to become a Fellow