

Rare case of spindle cell haemangioma of oral cavity

Kiran Jot,¹ Smita Manchanda,² Ajoy Roychoudhury,³ Deepika Mishra¹

¹Department of Oral Pathology and Microbiology, Center for Dental Education and Research, All India Institute of Medical Sciences, New Delhi, India

²Department of Radiodiagnosis, All India Institute of Medical Sciences, New Delhi, India

³Oral and Maxillofacial Surgery, Center for Dental Education and Research, All India Institute of Medical Sciences, New Delhi, India

Correspondence to
Dr Deepika Mishra;
deepika1904@gmail.com

Accepted 3 June 2022

SUMMARY

Spindle cell haemangioma (SCH) is a slow growing, benign vascular lesion with a preference for the distal extremities. Its occurrence in the oral cavity is rare. Clinically, it presents as solitary or multiple subcutaneous nodules, therefore, it could be considered in the differential diagnosis of benign soft tissue tumours. Microscopically it mimics some malignant vascular tumours and it is necessary to differentiate it from other malignant vascular lesions. We report a case of SCH in anterior mandibular region of a young male in his 20s. Although it is a benign lesion, the reported case displayed extensive areas of muscle infiltration and necrosis. After studying the radiographic findings and considering the absence of cellular atypia, a final diagnosis of SCH was made. Literature survey suggests that this is the eleventh case of SCH reported in oral cavity.

BACKGROUND

Spindle cell haemangioma (SCH) is a benign vascular tumour that usually occurs in the subcutaneous tissue of distal extremities.¹ Previously, it was considered as haemangioendothelioma by Weiss and Enzinger and shared the features of benign haemangioma and malignant angiosarcoma in its behaviour.² In 1996, WHO renamed it as spindle cell haemangioma. Now, according to the classification International Society for the Study of Vascular Anomalies (2018), it has been included under the category of benign vascular tumours.³

SCH can occur either sporadically or in association with syndromic disorders (10% of cases) such as Klippel-Trenaunay-Weber, Maffucci, epithelioid haemangioendothelioma, early onset varicose veins, lymphoedema and superficial cutaneous lymphatic malformations.^{1,4} It mainly affects the distal extremities, but may occur at other sites such as the chest wall, genital area, head and neck region. It has been rarely reported in oral cavity. Microscopically, it is characterised by presence of cavernous vascular channels and spindle cell proliferation.⁴

Here, we describe a case of SCH in mandibular anterior region of a young male. To the best of our knowledge, this is the eleventh case of SCH reported in the oral cavity.

CASE PRESENTATION

A male in his 20s reported to our clinic with a primary symptom of swelling in the chin region noticed over 2 years. On intraoral examination, firm, well-defined, compressible, irreducible, non-fluctuant, painless and non-pulsatile swelling of size 3×3 cm was palpated in mandibular labial vestibule.

INVESTIGATIONS

On radiographic examination, MR angiography revealed lobulated hyperintense lesion showing postcontrast enhancement in the subcutaneous plane of the submental region in midline. Lesion was extending to the right side with multiple tortuous vascular channels, suggestive of a vascular malformation. MRI (T2-weighted sequences) revealed mildly hyperintense lesion, which led to scalloping and thinning of outer cortex of mandible. The appearance was suggestive of a soft tissue tumour, possibly of vascular origin (figure 1A,B). Ultrasonography showed well-defined echogenic lesion measuring approximately 3.6×1.9 cm nestled in the subcutaneous plane of the right side of chin. It displayed a bunch of vessels with predominantly low resistance arterial flow evident on doppler imaging (figure 1C,D). Based on clinical and radiological information, a series of differential diagnosis were considered including haemangioma/vascular tumour, peripheral giant cell lesion, pyogenic granuloma, peripheral ossifying fibroma and other mesenchymal tumours such as neurofibroma and schwannoma.

The macroscopic examination of the excised lesion showed dark brown tissue and was firm in consistency (figure 2). On light microscopy study, the lesional tissue was composed of variably sized blood vessels, budding capillaries and highly cellular areas. The tumour cells were seen infiltrating the muscle and adipose tissue. Cellular areas consisted of spindle shaped tumour cells with vesicular to hyperchromatic nuclei and a few regions showed epithelioid tumour cells with enlarged vesicular nuclei and eosinophilic cytoplasm. The multiple, thin walled blood filled spaces lined by endothelial cells were seen, engorged with red blood cells and eosinophilic material. Stroma showed mild chronic inflammatory cell infiltrate interspersed with areas of necrosis and haemorrhage. Tumour cells were immunopositive for CD31 and CD34 (figure 3). Based on the radiological and histopathological features, the final diagnosis of spindle cell haemangioma was tendered.

TREATMENT

After the discussion with multidisciplinary team and considering the high vascularity of the lesion and young age, the lesion was removed surgically followed by electrocauterisation to avoid inadvertent bleeding under general anaesthesia. The overlying mucosa was excised. The borders of the lesion were demarcated in a meticulous manner by dissecting around the lesion followed by its complete removal. As the posterior margin was not easily discernible, the periosteum attached to the lesion was removed in this region.



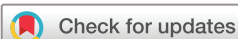

© BMJ Publishing Group Limited 2022. No commercial re-use. See rights and permissions. Published by BMJ.

To cite: Jot K, Manchanda S, Roychoudhury A, et al. *BMJ Case Rep* 2022;**15**:e249600. doi:10.1136/bcr-2022-249600

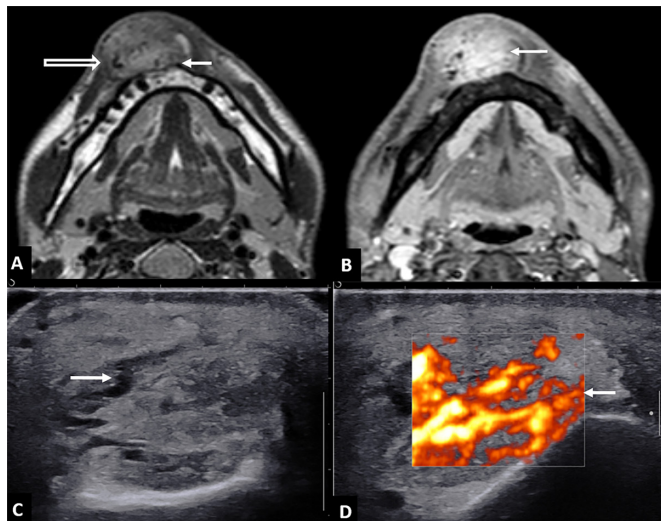

Figure 1 (A) MRI face-axial T2-weighted image shows a lobulated lesion in the subcutaneous plane of the chin, slightly to the right of the midline. Lesion is of intermediate signal intensity with few internal flow voids (arrow). The posterior margin is not well defined and is causing scalloping and mild thinning of the cortex of the underlying bone (open arrow). (B) Postcontrast T1-weighted image shows the moderate postcontrast enhancement (arrow). (C) Sagittal ultrasonography image reveals a heterogenous, solid lesion in the subcutaneous plane. The mass is predominantly echogenic with linear anechoic areas (arrow) which show colour flow on Doppler evaluation. (D) Power Doppler evaluation shows the markedly increased vascularity (arrow) within the lesion.

Since the recurrence rate of head and neck SCH is low as compared with cutaneous SCH,^{5,6} surgical excision was performed, which is considered as the standard treatment. Follow-up at 8 months revealed no recurrence of the lesion.

DISCUSSION

Oral pathologists may be unfamiliar with the histopathological features of SCH in view of the rarity of its occurrence in the oral cavity. SCH is a slow growing tumour; presenting as dermal or subcutaneous nodules and mainly affects the distal extremities. Superficial lesions appear bluish while the deeper lesions appear skin coloured due to the difference in the thickness of skin cover over the lesion. SCH mostly occur in middle-aged patients but may appear at any age^{1,4,7} (table 1)

Clinically, it presents as solitary or multiple subcutaneous nodules, so it could be considered in the differential diagnosis of benign soft tissue tumours. Published literature suggests that majority of cases occur in adult population. The mean age of

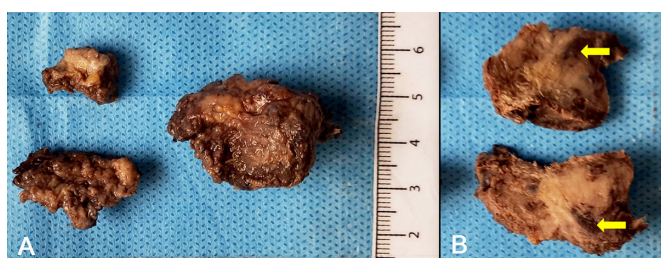

Figure 2 Gross specimen. (A) Well circumscribed brownish firm tissues. (B) Cut surface was smooth and light brown in colour. Focal dark brown necrotic areas (yellow arrow) were also appreciated.

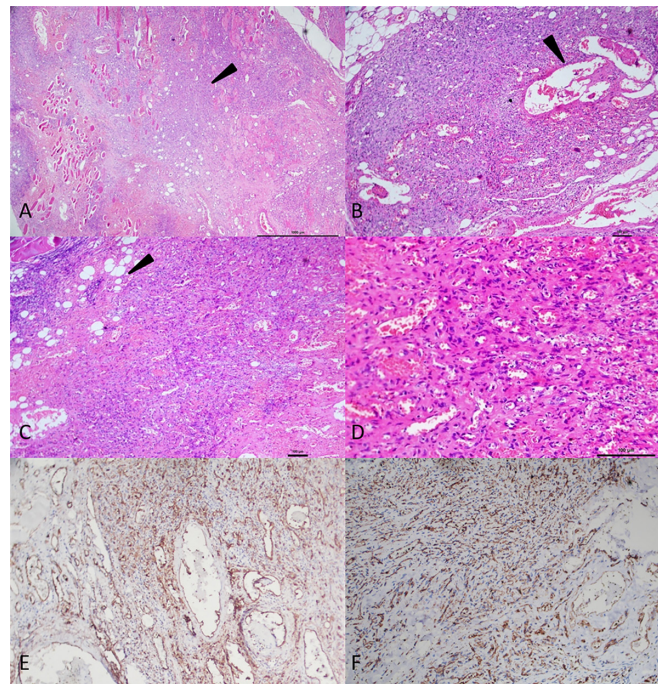

Figure 3 (A) Photomicrograph showed variably sized blood vessels, budding capillaries and highly cellular areas (black arrow) with tumour cells infiltrating the muscle. (B) Dilated blood vessels (black arrow) present adjacent to cellular areas of spindle cells. (C) Tumour cells showed infiltration into adipose tissue (black arrow). (D) Cellular areas were consisting of spindle shaped tumour cells and variably sized blood vessels. (E and F) Tumour cells were immunopositive for CD34 and CD31, respectively.

occurrence is in the fourth decade with two cases reported from a younger population.^{5,8} Male to female ratio was 1.2:1. The maximum reported size of the lesion was 3 cm and the longest duration of lesion existence prior to its diagnosis was reported as 5 years.⁶ Approximately 10% of cases were associated with some inherited syndromes. Cai *et al* reported a case of SCH of lower lip in a 34 years female associated with Maffucci syndrome.⁹

Microscopically, it presents as well-circumscribed mass surrounded by fibrous connective tissue showing a range of cellularity, imparting it a lobular architecture.¹⁰ Variably sized blood vessels along with solid cellular areas are recognised as characteristic features. Solid cellular areas consist of spindle shaped cells with plump vesicular to hyperchromatic nuclei with some regions also showing epithelioid shaped endothelial cells. Vascular cavernous spaces are lined by endothelial cells and also contain erythrocytes.¹¹ Similar features were found in our case. Additionally, there was evidence of muscle and adipose tissue infiltration with a few areas of necrosis and the lesion lacked a definite capsule. However, prominent cytological atypia and mitotic figures were absent. It is necessary to differentiate SCH from other vascular tumours such as Kaposi sarcoma and angiosarcoma because the latter are malignant lesions.⁷ In SCH, the presence of phleboliths in cavernous vessels and plump endothelial cells can differentiate it histologically from Kaposi's sarcoma. Slit-spaces can be seen in Kaposi's sarcoma, but it is not a prominent feature of SCH. Ancillary methods like immunohistochemistry are very useful to differentiate SCH from Kaposi's sarcoma. Human herpesvirus 8 positivity is found in Kaposi's sarcoma but is absent in SCH. Histologically, a lack of infiltrative growth pattern, significant nuclear atypia, high mitotic rate and

Table 1 Review of literature showing spindle cell haemangioma of oral cavity since 1995–2021

S. No.	Author(s)	Age (years)/sex	Site	Duration	Size of tumour (cm)	Immunohistochemistry	Associated syndrome
1	Tosios <i>et al</i> ⁶	12/F	Mandibular buccal fold	N/A	1	Vimentin, factor VIII-associated antigen	N/A
2	Ide <i>et al</i> ¹¹	55/M	Palate	3 months	1.2	Factor VIII-related antigen, CD34, CD31, vimentin, SMA	N/A
3	Sheehan <i>et al</i> ⁷	44/M	Buccal mucosa	N/A	1	CD31 and CD34	N/A
4	Tosios <i>et al</i> ⁴	29/F	Upper lip	1 year	1×0.7	Factor VIII, CD34, SMA and Ki-67, CD68-focal positive. Oestrogen receptor-negative	N/A
5	Cai <i>et al</i> ⁹	34/F	Lower lip	2 years	2×2×1	Vimentin, CD34, CD31, lymphatic endothelial cell marker D2-40 and α-SMA. S-100 protein, keratin (AE1/AE3) and CK19-negative	Maffucci syndrome
6	Chavva <i>et al</i> ¹³	33/M	Below tongue	8 months	1×1.5	CD34 and CD31	N/A
7	French <i>et al</i> ¹	52/F	Dorsum of tongue	6 months	2	CD31	N/A
8	Murakami <i>et al</i> ⁶ 2018	41/F	Upper lip	5 years	3×2	CD34, CD31, factor VIII, SMA and WT-1 S100 protein, AE1/AE3, D2-40 and EMA-negative	N/A
9	Saikrishna <i>et al</i> ⁵	10/M	Maxillary buccal vestibular fold	2 weeks	2.5×1.5	CD31	N/A
10	Panda <i>et al</i> ¹⁰	32/M	Lower lip	N/A	2.5×1.5×1	CD31	N/A
11	Our case	25/M	Mandibular labial vestibule	2 years	3×3	CD 31, CD34	N/A

EMA, epithelial membrane antigen; F, female; M, male; N/A, not available; SMA, smooth muscle actin.

atypical mitotic figures differentiate SCH from angiosarcoma.¹² On immunohistochemical analysis, CD31 and CD34 markers are helpful to deduce the origin of tumour cells in SCH. Along with these, IHC positivity for factor VIII and SMA is also present in SCH and can help in its diagnosis.^{4 7 13}

Clinical and radiological characterisation of vascular anomalies of the head and neck is necessary for guiding the appropriate treatment. A multidisciplinary approach is essential for the management of head and neck vascular anomalies. Spectral and colour Doppler ultrasonography and dynamic time resolved MR angiography are helpful to differentiate high and low flow vascular anomalies. Embolisation and sclerotherapy are the primary treatment options for these vascular lesions.¹⁴ Nair *et al* described a simplified algorithm for effective management of vascular lesions requiring surgery.¹⁵

SCH is a rare benign vascular tumour of oral cavity and histologically it mimics some malignant vascular tumours. Therefore, it is essential to recognise this entity to avoid misdiagnosis and to differentiate it from other malignant vascular lesions.

Learning points

- ▶ Spindle cell haemangioma (SCH) is a rare slow growing benign vascular tumour.
- ▶ Present report is the eleventh case of SCH reported in oral cavity.
- ▶ Histopathologically, it mimics some malignant vascular tumours, which need to be carefully excluded to avoid misdiagnosis.

Contributors DM did conception and design of the case, gave final approval and is the guarantor of manuscript. KJ, AR, SM, DM performed acquisition of data (laboratory or clinical/literature search), analysis and interpretation of data collected and drafting of article and/or critical revision.

Funding The authors have not declared a specific grant for this research from any funding agency in the public, commercial or not-for-profit sectors.

Competing interests None declared.

Patient consent for publication Consent obtained directly from patient(s)

Provenance and peer review Not commissioned; externally peer reviewed.

Case reports provide a valuable learning resource for the scientific community and can indicate areas of interest for future research. They should not be used in isolation to guide treatment choices or public health policy.

REFERENCES

- French KEM, Felstead AM, Haacke N, *et al*. Spindle cell haemangioma of the tongue: spindle cell haemangioma. *J Cutan Pathol* 2016;43:1025–7.
- Weiss SW, Enzinger FM. Spindle cell hemangiopericytoma. A low-grade angiosarcoma resembling a cavernous hemangioma and Kaposi's sarcoma. *Am J Surg Pathol* 1986;10:521–30.
- Dasgupta R, Fishman SJ. ISSVA classification. *Semin Pediatr Surg* 2014;23:158–61.
- Tosios KI, Gouveris I, Sklavounou A, *et al*. Spindle cell hemangioma (hemangiopericytoma) of the head and neck: case report of an unusual (or underdiagnosed) tumor. *Oral Surg Oral Med Oral Pathol Oral Radiol Endod* 2008;105:216–21.
- Saikrishna D, Mahesh KP, Hiriyanna NM. Spindle cell haemangioma in head and neck: report of an uncommon vascular lesion and review of treatment modalities till present. *Oral Maxillofac Surg Cases* 2020;6:100149.
- Murakami K, Yamamoto K, Sugiura T, *et al*. Spindle cell hemangioma in the mucosa of the upper lip: a case report and review of the literature. *Case Rep Dent* 2018;2018:1–7.
- Sheehan M, Roumpf SO, Summerlin D-J, *et al*. Spindle cell hemangioma: report of a case presenting in the oral cavity. *J Cutan Pathol* 2007;34:797–800.
- Tosios K, Koutlas IG, Kapranos N, *et al*. Spindle-cell hemangiopericytoma of the oral cavity. A case report. *J Oral Pathol Med* 1995;24:379–82.
- Cai Y, Wang R, Chen X-M. Maffucci syndrome with the spindle cell hemangiomas in the mucosa of the lower lip: a rare case report and literature review: Maffucci syndrome with spindle cell hemangioma. *J Cutan Pathol* 2013;40:661–6.
- Panda S, Padhiary S, Champatiray S, *et al*. Spindle cell hemangioma of lower lip: the fourth case report with review of literature. *J Maxillofac Oral Surg* 2021;10.
- Ide F, Obara K, Enatsu K, *et al*. Rare vascular proliferations of the oral mucosa. *Oral Surg Oral Med Oral Pathol Oral Radiol Endod* 2004;97:75–8.
- Marušić Z, Billings SD. Histopathology of spindle cell vascular tumors. *Surg Pathol Clin* 2017;10:345–66.
- Chavva S, Priya MH, Garlapati K, *et al*. Rare case of spindle cell haemangioma. *J Clin Diagn Res* 2015;9:ZD19.
- Bertino F, Trofimova AV, Gilyard SN, *et al*. Vascular anomalies of the head and neck: diagnosis and treatment. *Pediatr Radiol* 2021;51:1162–84.
- Nair SC, Spencer NJ, Nayak KP, *et al*. Surgical management of vascular lesions of the head and neck: a review of 115 cases. *Int J Oral Maxillofac Surg* 2011;40:577–83.

Copyright 2022 BMJ Publishing Group. All rights reserved. For permission to reuse any of this content visit <https://www.bmj.com/company/products-services/rights-and-licensing/permissions/>
BMJ Case Report Fellows may re-use this article for personal use and teaching without any further permission.

Become a Fellow of BMJ Case Reports today and you can:

- ▶ Submit as many cases as you like
- ▶ Enjoy fast sympathetic peer review and rapid publication of accepted articles
- ▶ Access all the published articles
- ▶ Re-use any of the published material for personal use and teaching without further permission

Customer Service

If you have any further queries about your subscription, please contact our customer services team on +44 (0) 207111 1105 or via email at support@bmj.com.

Visit casereports.bmj.com for more articles like this and to become a Fellow