

Correction: *Acute subretinal abscess in Staphylococcus aureus septicaemia with endophthalmitis showcased by multimodal retinal imaging and with 2-year follow-up*

Prajapati R, Newton P, Ahmad S, *et al.* Acute subretinal abscess in *Staphylococcus aureus* septicaemia with endophthalmitis showcased by multimodal retinal imaging and with 2-year follow-up. *BMJ Case Rep* 2018;**11**:e227288. doi: 10.1136/bcr-2018-227288.

This article was previously published with an error. The corresponding author's name should be written with initial. Simon Kelly should be Simon P Kelly.

© BMJ Publishing Group Limited 2018. No commercial re-use. See rights and permissions. Published by BMJ.

BMJ Case Rep 2018;**11**:e227288corr1. doi:10.1136/bcr-2018-227288corr1



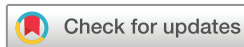

Copyright 2018 BMJ Publishing Group. All rights reserved. For permission to reuse any of this content visit <https://www.bmj.com/company/products-services/rights-and-licensing/permissions/>
BMJ Case Report Fellows may re-use this article for personal use and teaching without any further permission.

Become a Fellow of BMJ Case Reports today and you can:

- ▶ Submit as many cases as you like
- ▶ Enjoy fast sympathetic peer review and rapid publication of accepted articles
- ▶ Access all the published articles
- ▶ Re-use any of the published material for personal use and teaching without further permission

For information on Institutional Fellowships contact consortiasales@bmjgroup.com

Visit casereports.bmj.com for more articles like this and to become a Fellow