

## Correction: *An unusual ocular manifestation of multiple myeloma*

McGrath R, Whitlow S, McCabe GA, *et al.* An unusual ocular manifestation of multiple myeloma. *BMJ Case Reports CP* 2022;**15**:e247863. doi: 10.1136/bcr-2021-247863

This article has been corrected since it was first published online. The article title has been updated.

Case reports provide a valuable learning resource for the scientific community and can indicate areas of interest for future research. They should not be used in isolation to guide treatment choices or public health policy.

© Author(s) (or their employer(s)) 2022. No commercial re-use. See rights and permissions. Published by BMJ.

*BMJ Case Rep* 2022;**15**:e247863corr1. doi:10.1136/bcr-2021-247863corr1



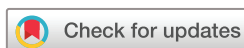

Copyright 2022 BMJ Publishing Group. All rights reserved. For permission to reuse any of this content visit <https://www.bmj.com/company/products-services/rights-and-licensing/permissions/>  
BMJ Case Report Fellows may re-use this article for personal use and teaching without any further permission.

Become a Fellow of BMJ Case Reports today and you can:

- ▶ Submit as many cases as you like
- ▶ Enjoy fast sympathetic peer review and rapid publication of accepted articles
- ▶ Access all the published articles
- ▶ Re-use any of the published material for personal use and teaching without further permission

### Customer Service

If you have any further queries about your subscription, please contact our customer services team on +44 (0) 207111 1105 or via email at [support@bmj.com](mailto:support@bmj.com).

Visit [casereports.bmj.com](http://casereports.bmj.com) for more articles like this and to become a Fellow