

Cutaneous larva migrans with pulmonary involvement

Douglas Maslin, Marc Wallace

Correspondence to
Dr Douglas Maslin,



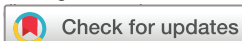

To cite: Maslin D, Wallace M. *BMJ Case Rep* Published Online First: [please include Day Month Year]. doi:10.1136/bcr-2017-223508

Douglas Maslin, Marc Wallace. Cutaneous larva migrans with pulmonary involvement. *BMJ Case Rep* 2018. doi:10.1136/bcr-2017-223508.

This article has been withdrawn. With no admission of liability, BMJ has removed this

article voluntarily at the request of the patient concerned.

© BMJ Publishing Group Ltd (unless otherwise stated in the text of the article) 2018. All rights reserved. No commercial use is permitted unless otherwise expressly granted.

Copyright 2018 BMJ Publishing Group. All rights reserved. For permission to reuse any of this content visit <http://group.bmj.com/group/rights-licensing/permissions>.
BMJ Case Report Fellows may re-use this article for personal use and teaching without any further permission.

Become a Fellow of BMJ Case Reports today and you can:

- ▶ Submit as many cases as you like
- ▶ Enjoy fast sympathetic peer review and rapid publication of accepted articles
- ▶ Access all the published articles
- ▶ Re-use any of the published material for personal use and teaching without further permission

For information on Institutional Fellowships contact consortiasales@bmjgroup.com

Visit casereports.bmj.com for more articles like this and to become a Fellow