

## ***Withdrawn: Cutaneous larva migrans with pulmonary involvement***

---

Maslin D, Wallace M. Cutaneous larva migrans with pulmonary involvement. *BMJ Case Rep*. Published Online: 12 Jan 2018. doi: 10.1136/bcr-2017-223508.

With no admission of liability, BMJ has removed this article voluntarily at the request of the patient concerned.

© BMJ Publishing Group Ltd (unless otherwise stated in the text of the article) 2018. All rights reserved. No commercial use is permitted unless otherwise expressly granted.

*BMJ Case Rep* 2018. doi:10.1136/bcr-2017-223508wit



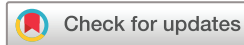

Copyright 2018 BMJ Publishing Group. All rights reserved. For permission to reuse any of this content visit <http://group.bmj.com/group/rights-licensing/permissions>.  
BMJ Case Report Fellows may re-use this article for personal use and teaching without any further permission.

Become a Fellow of BMJ Case Reports today and you can:

- ▶ Submit as many cases as you like
- ▶ Enjoy fast sympathetic peer review and rapid publication of accepted articles
- ▶ Access all the published articles
- ▶ Re-use any of the published material for personal use and teaching without further permission

For information on Institutional Fellowships contact [consortiasales@bmjgroup.com](mailto:consortiasales@bmjgroup.com)

Visit [casereports.bmj.com](http://casereports.bmj.com) for more articles like this and to become a Fellow