

Bilateral ischaemic optic neuropathy and retinopathy along with cortical infarct in a case of Takayasu disease

Nripen Gaur,¹ Pradeep Sharma,¹ Brijesh Takkar,¹ Jagjeet Singh²

¹Ophthalmology, Dr Rajendra Prasad Centre for Ophthalmic Sciences, All India Institute of Medical Sciences, New Delhi, Delhi, India

²Radiology, All India Institute of Medical Sciences, New Delhi, Delhi, India

Correspondence to

Professor Pradeep Sharma, drpsharma57@yahoo.com

Accepted 30 May 2017

DESCRIPTION

A 27-Year-old female presented with complaints of sudden onset visual loss along with right sided deviation of the angle of mouth since past 30 days. Vision loss had worsened in the last week. There was history of severe headache which was not associated with vomiting. There was no history of any other neurological deficit or prior systemic illness. Examination for cranial nerve function revealed a left sided upper motor neuron facial nerve palsy and rest of the neurological examination was within normal limits. On ocular examination, the patient had best-corrected visual acuity of light perception (PL) in right eye (RE) and 6/36 in left eye (LE). A grade four relative afferent pupillary defect was noted in RE, while slit lamp examination and tonometry were normal. On fundus examination, RE optic disc had yellowish-white pallor while LE optic disc had temporal pallor (figure 1A,B). Multiple retinal micro-aneurysms were present diffusely in both eyes.

Fundus fluorescein angiography revealed delayed filling of the retinal vessels. It confirmed the retinal findings and ruled out capillary non-perfusion and neo-vascularisation (figure 1C,D). Erythrocyte sedimentation rate and C reactive protein were abnormally raised. MRI scan was done which revealed an acute infarction of the right anterior centrum

semiovale (figure 2A,B). Magnetic resonance arteriography (MRA) revealed uniformly thickened non enhancing wall of the major aortic arch branches, along with diffuse long segment narrowing of the arteries (figure 2C). Based on the retinal and MRA findings, the patient was diagnosed to be a case of bilateral ischaemic optic neuropathy with seventh nerve palsy secondary to Takayasu disease. The patient was started on oral steroids. At 3 months of follow-up visual acuity in LE had improved to 6/12, however, there was no improvement in the visual acuity of RE.

Takayasu arteritis is a systemic disease and T-cell mediated autoimmune reaction against the vessel wall components is accepted to be the cause.¹ The clinical features include absent or diminished peripheral pulses, hypertension, vascular bruits, retinopathy, dyspnoea and headache. Ocular findings include microaneurysms, ocular ischemia and neovascular glaucoma.²

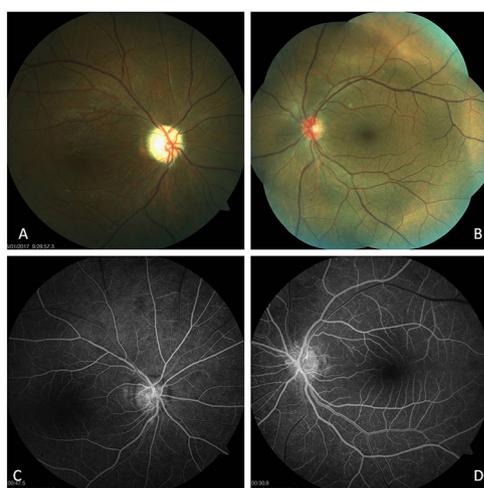

Figure 1 (A,B) Clinical photograph showing total disc pallor in RE along with temporal disc pallor in LE. (C,D) Early phase FFA images of both eyes revealing microaneurysms. These are seen to be scattered diffusely, giving the image a starry-sky appearance.

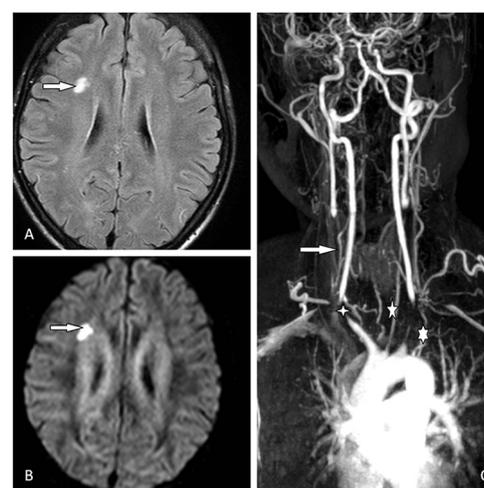

Figure 2 (A) MRI fluid-attenuated inversion recovery image shows a hyper-intense focus located in the right peri-ventricular region. (B) This focus showed diffusion restriction on diffusion weighted image image, suggesting an acute infarct. (C) Magnetic resonance angiography imaging showed narrowing of the brachiocephalic artery and narrowing of the proximal right subclavian artery involving the origin of right vertebral artery (four pointed star). There is long segment narrowing of right common carotid artery (arrow). There is also long segment narrowing of the left common carotid artery (five pointed star) with narrowing of proximal left subclavian artery involving origin of left vertebral artery (six pointed star).



CrossMark

To cite: Gaur N, Sharma P, Takkar B, et al. *BMJ Case Rep* Published Online First: [please include Day Month Year]. doi:10.1136/bcr-2017-220970

Retinopathy in Takayasu disease has been staged through milder stages of distension of veins and micro-aneurysms, to arterio-venous anastomoses and severe vision threatening ocular complications.³ In our case, presence of retinal micro-aneurysms and facial palsy alerted us to the possibility of arteritis related ischemia.

Contributors BT and NG contributed to diagnosis, work-up, writing the manuscript and performing critical revision. JS contributed to diagnosis and management. PS holds the overall responsibility to the presentation, and contributed in diagnosis and performing critical revision of the manuscript.

Competing interests None declared.

Patient consent Obtained.

Provenance and peer review Not commissioned; externally peer reviewed.

© BMJ Publishing Group Ltd (unless otherwise stated in the text of the article) 2017. All rights reserved. No commercial use is permitted unless otherwise expressly granted.

Learning points

- ▶ Ischaemic optic neuropathy is a rare complication of Takayasu disease.
- ▶ Physicians should have a high index of suspicion in young cases with bilateral involvement of the optic nerves and retinal microaneurysms.

REFERENCES

1. Seko Y, Minota S, Kawasaki A, *et al*. Perforin-secreting killer cell infiltration and expression of a 65-kD heat-shock protein in aortic tissue of patients with Takayasu's arteritis. *J Clin Invest* 1994;93:750–8.
2. Kiyosawa M, Baba T. Ophthalmological findings in patients with Takayasu disease. *Int J Cardiol* 1998;66:S141–S147.
3. Peter J, David S, Danda D, *et al*. Ocular manifestations of Takayasu arteritis: a cross-sectional study. *Retina* 2011;31:1170–8.

Copyright 2017 BMJ Publishing Group. All rights reserved. For permission to reuse any of this content visit <http://group.bmj.com/group/rights-licensing/permissions>.
BMJ Case Report Fellows may re-use this article for personal use and teaching without any further permission.

Become a Fellow of BMJ Case Reports today and you can:

- ▶ Submit as many cases as you like
- ▶ Enjoy fast sympathetic peer review and rapid publication of accepted articles
- ▶ Access all the published articles
- ▶ Re-use any of the published material for personal use and teaching without further permission

For information on Institutional Fellowships contact consortiasales@bmjgroup.com

Visit casereports.bmj.com for more articles like this and to become a Fellow