

Rhombencephalosynapsis

Stephanie Arrigo, Reuben Grech

Radiology, Mater Dei Hospital, Msida, Malta

Correspondence to
Dr Stephanie Arrigo,
Steffianastasi@gmail.com

Accepted 16 October 2017

DESCRIPTION

A baby boy was born to healthy, unrelated parents at 34 weeks gestation by caesarean section in view of an antenatal ultrasound diagnosis of hydrocephalus. Mother had a previous miscarriage at 13 weeks gestation of a twin pregnancy. At birth, the boy weighed 2.47kg, was well and did not require resuscitation. Pregnancy was unremarkable with no significant events. At birth, a large head circumference was noted, but fontanelles were soft. The Apgar score was 9 at 1 and 10 min, baby had a good cry and was moving all four limbs. A CT scan of brain was done at 1-day old which showed obstructive

hydrocephalus at the level of the cerebral aqueduct. A ventriculoperitoneal (VP) shunt was inserted at 1-week old. The boy showed slow development over the subsequent years, he never suffered from seizures, however required growth hormone therapy. A small atrial septal defect was noted on echocardiogram. An MRI scan of head at 8 years and 8 months was done in view of developmental delay. This showed a normally sited VP shunt and no hydrocephalus. Rhombencephalosynapsis was diagnosed with the absence of the cerebellar vermis and fusion of the cerebellar hemispheres, with transversely oriented inferior cerebellar folia. To date, no genetic diagnosis has been found.

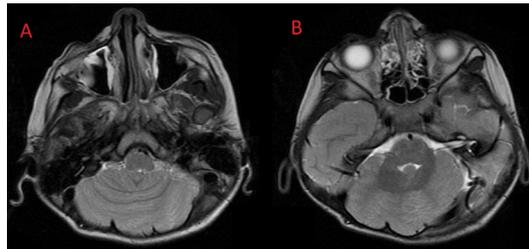

Figure 1 Axial T2-weighted images through the posterior fossa demonstrate fusion of the cerebellar hemispheres, with transversely oriented inferior cerebellar folia (panel A). The caudal cerebellar vermis is deficient (panel B). Note the abnormally shaped 4th ventricle which assumes a 'key hole' shape (panel B). The radiological features are consistent with rhombencephalosynapsis.

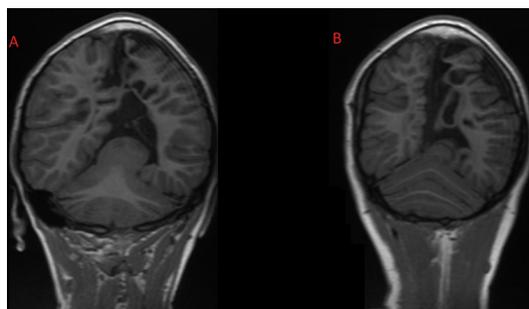

Figure 2 Coronal T1-weighted images confirm deficiency of the caudal vermis resulting in fusion of the cerebellar hemispheres (panel A). The cerebellar folia are noted to be horizontally oriented (panel B). Incidental note is also made of established bilateral parieto-occipital infarcts, the cause of which could not be identified.

Learning points

- ▶ Rhombencephalosynapsis is a rare, idiopathic abnormality of the posterior fossa, characterised by the absence of the cerebellar vermis and fusion of the cerebellar hemispheres (figures 1 and 2). Fusion may or may not include the cerebellar peduncles and colliculi and the dentate nuclei.^{1,2}
- ▶ Associated with several other anomalies, particularly of the midline. These include supratentorial anomalies, most commonly ventriculomegaly due to aqueductal stenosis. The corpus callosum may be normal, dysplastic or hypoplastic.²
- ▶ Cerebellar abnormalities may be difficult to be detected on CT; MRI outlines the abnormality more clearly and hence rhombencephalosynapsis has been increasingly reported since the invention of MRI.^{1,2}

Contributors SA wrote the attached case report, under the guidance of RG, who provided the images obtained during routine practice.

Competing interests None declared.

Patient consent Guardian consent obtained.

Provenance and peer review Not commissioned; externally peer reviewed.

© BMJ Publishing Group Ltd (unless otherwise stated in the text of the article) 2017. All rights reserved. No commercial use is permitted unless otherwise expressly granted.

REFERENCES

- 1 Fcy L, Barnes PD. A Case Report of Rhombencephalosynapsis. *HK J Paediatr* 2006;11:157–9.
- 2 Mendonca JL, Natal MR, Viana SL, *et al.* Rhombencephalosynapsis: CT and MRI findings. *Neurol India* 2004;52:118–20.



To cite: Arrigo S, Grech R. *BMJ Case Rep* Published Online First: [please include Day Month Year]. doi:10.1136/bcr-2017-220211

Copyright 2017 BMJ Publishing Group. All rights reserved. For permission to reuse any of this content visit <http://group.bmj.com/group/rights-licensing/permissions>.
BMJ Case Report Fellows may re-use this article for personal use and teaching without any further permission.

Become a Fellow of BMJ Case Reports today and you can:

- ▶ Submit as many cases as you like
- ▶ Enjoy fast sympathetic peer review and rapid publication of accepted articles
- ▶ Access all the published articles
- ▶ Re-use any of the published material for personal use and teaching without further permission

For information on Institutional Fellowships contact consortiasales@bmjgroup.com

Visit casereports.bmj.com for more articles like this and to become a Fellow