

Suspected case of chronic bullous disease of childhood in a rural area of Southern Mozambique

Rosauro Varo,^{1,2} Sheila Fernández-Luis,³ Antonio Siteo,² Quique Bassat^{1,2,4}

¹Instituto de Salud Global
Barcelona, Barcelona, Spain
²Centro de Investigación em
Saude de Manhica, Manhica,
Maputo, Mozambique
³Hospital Universitario de
Salamanca, Salamanca, Castilla
y León, Spain
⁴ICREA, Pg. Lluís Companys
23, 08010 Barcelona, Spain

Correspondence to

Dr Quique Bassat,
quique.bassat@isglobal.org

Accepted 10 February 2017

DESCRIPTION

Chronic bullous disease of childhood (CBDC) is the most common, non-hereditary, autoimmune blistering disorder of childhood. This rare condition, characterised by linear IgA staining on direct immunofluorescence of the basement membrane of the squamous epithelium, has been considered the paediatric variant of adult linear IgA disease,¹ although CBDC tends to occur in children less frequently, usually as a response to neoplasms or drug hypersensitivity.

The clinical hallmark of this condition is the abrupt appearance on normal or erythematous skin of many large, tense bullae, filled with clear or sometimes haemorrhagic fluid and acquiring the typical rosette-like pattern of 'string of pearls' (figure 1), with or without associated pruritus. Bullae predominantly appear in the genital and buttocks area, although they can also appear in the

trunk, extremities and face (figure 2). Mucous membranes may also be affected. Secondary impetiginisation may be frequent, but scarring sequelae are not common. The disease is often self-limiting, but may persist for months or even years, with occasional recurrences, before complete resolution, usually by puberty.

Diagnostic confirmation requires direct immunofluorescence studies, where IgA linear deposition at the dermal-epidermal junction of peri-lesional skin areas can be observed. In resource-constrained settings, however, where such diagnostic methods are seldom available, diagnosis remains clinical, but requires the exclusion of other diseases such as bullous pemphigoid, dermatitis herpetiformis or erythema multiforme.^{2,3}

The majority of cases respond well to long-term oral dapsone, or sulfapyridine. Alternatively, oral or systemic corticosteroids or tacrolimus can be



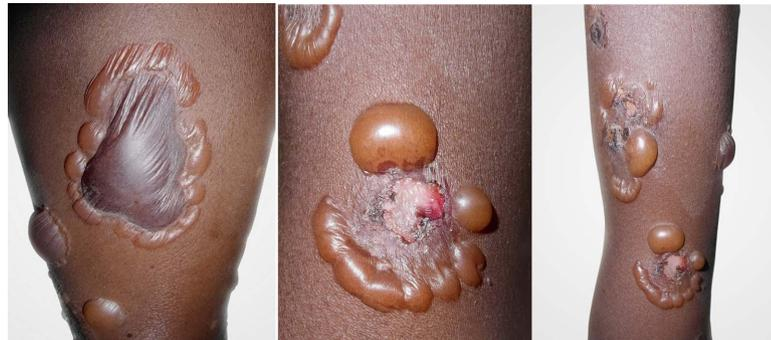

Figure 1 Classic 'string of pearls' or 'cluster of jewels' pattern of lesions with tense vesicles arising at the periphery of old lesions, located in the extremities and genital area of an HIV-negative male Mozambican child aged 8 years, with no other significant diseases.



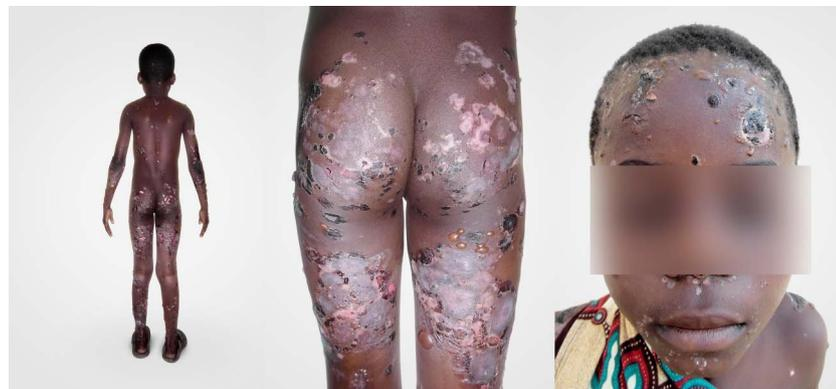

Figure 2 Generalised distribution in the same child of a heterogeneous set of cutaneous lesions, including vesicles, tense bullae and impetiginised erosions. Lesions resolved completely about 4 months after the initiation of oral corticosteroids, as dapsone was unavailable in Mozambique.



CrossMark

To cite: Varo R, Fernández-Luis S, Siteo A, et al. *BMJ Case Rep* Published online: [please include Day Month Year] doi:10.1136/bcr-2016-218315

effective, and sometimes may need to be complemented with topical or oral antibiotics.

Learning points

- ▶ Albeit rare, chronic bullous disease of childhood is the most frequent non-hereditary autoimmune blistering disease in childhood.
- ▶ In African settings, where diagnostic methods remain scarce, it is important to recognise clinically this disease, and initiate a specific long-term treatment with dapsone or corticosteroids.
- ▶ In spite of its impressive appearance, the disease is often self-limited and disappears by puberty.

Contributors RV managed the case, reviewed the literature, wrote and prepared the final manuscript. SF-L managed the case and reviewed the manuscript. AS managed the case and reviewed the manuscript. QB managed the case and reviewed the manuscript.

Competing interests None declared.

Patient consent Obtained.

Provenance and peer review Not commissioned; externally peer reviewed.

REFERENCES

- 1 Mintz EM, Morel KD. Clinical features, diagnosis, and pathogenesis of chronic bullous disease of childhood. *Dermatol Clin* 2011;29:459–62, ix.
- 2 Patsatsi A. Chronic bullous disease or linear IgA dermatosis of childhood—revisited. *J Genet Syndr Gene Ther* 2013;4:151.
- 3 Sansaricq F, Stein SL, Petronic-Rosic V. Autoimmune bullous diseases in childhood. *Clin Dermatol* 2012;30:114–27.

Copyright 2017 BMJ Publishing Group. All rights reserved. For permission to reuse any of this content visit <http://group.bmj.com/group/rights-licensing/permissions>.
BMJ Case Report Fellows may re-use this article for personal use and teaching without any further permission.

Become a Fellow of BMJ Case Reports today and you can:

- ▶ Submit as many cases as you like
- ▶ Enjoy fast sympathetic peer review and rapid publication of accepted articles
- ▶ Access all the published articles
- ▶ Re-use any of the published material for personal use and teaching without further permission

For information on Institutional Fellowships contact consortiasales@bmjgroup.com

Visit casereports.bmj.com for more articles like this and to become a Fellow